ABA:71763786

VMH



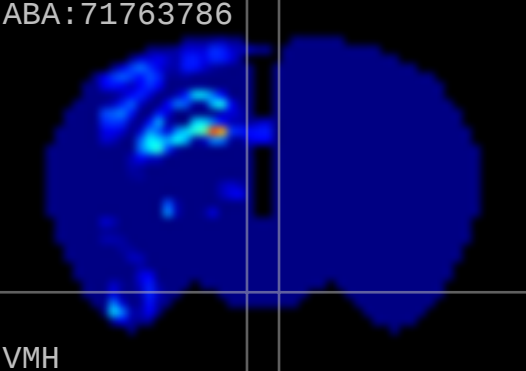

The image is a coronal brain scan, possibly a PET or SPECT scan, showing a localized area of high signal intensity (yellow/orange) in the left hemisphere, likely the VMH region. The rest of the brain is shown in blue. A vertical line divides the image into two halves.