ABA:71920519

Tu



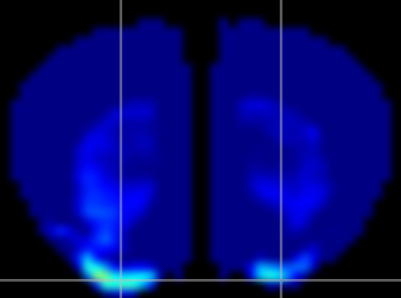

The image displays a coronal cross-section of a brain. The two cerebral hemispheres are visible, with a central sulcus separating them. At the bottom of each hemisphere, there are bright yellow and cyan-colored regions, likely indicating areas of increased metabolic activity or a specific anatomical feature. A white crosshair is superimposed on the image, with a vertical line passing through the center and a horizontal line intersecting it at the level of the highlighted areas.