ABA: 72004450

VA/VL



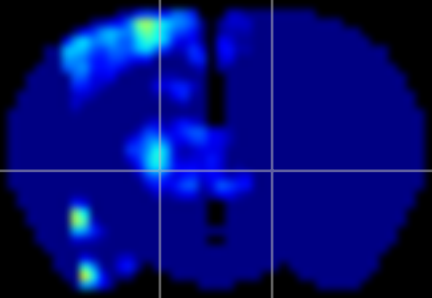

A brain scan image, likely a PET or SPECT scan, showing a cross-section of a human brain. The image is predominantly blue, indicating low levels of activity. There are several distinct areas of higher activity, represented by yellow and green colors, primarily located in the left hemisphere (viewer's left). These areas are concentrated in the frontal and parietal regions. A white crosshair is overlaid on the image, with the vertical line passing through the center of the brain and the horizontal line passing through the middle of the image.