ABA:72081554

Pn

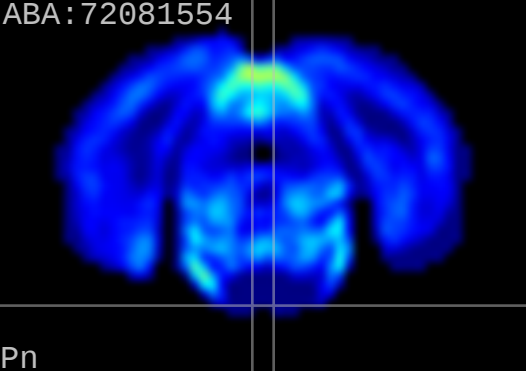

A brain scan image, likely a PET or SPECT scan, showing a cross-section of the brain. The image is predominantly blue, with a central region of higher intensity (yellow/green) indicating a focal area of activity. The image is labeled 'ABA:72081554' in the top left corner and 'Pn' in the bottom left corner. A vertical line is drawn through the center of the brain, and a horizontal line is drawn across the middle, intersecting at the center of the brain.