ABA: 72340122

VPM/VPL



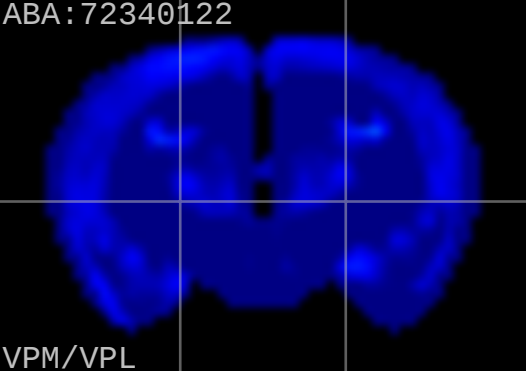

This figure shows an axial brain scan with a blue-colored region of activation in the posterior parietal cortex, specifically in the VPM/VPL area. The image is overlaid with a white grid. The text 'ABA: 72340122' is in the top left, and 'VPM/VPL' is in the bottom left.