ABA:73424038

VMH

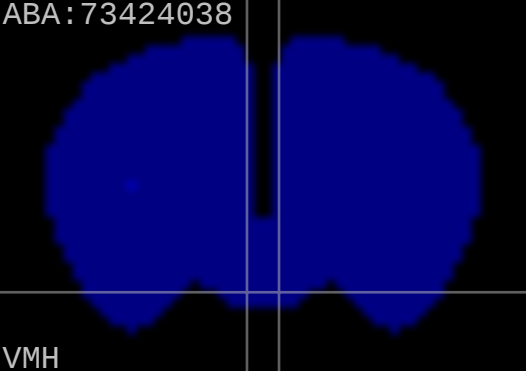

A coronal brain slice is shown with a blue highlighted region in the medial prefrontal cortex, labeled as VMH. The brain is centered on a vertical white line, and a horizontal white line passes through the middle of the slice. The blue region is located in the upper part of the brain, symmetrically on both sides of the midline.