ABA:73615782

OB posterior

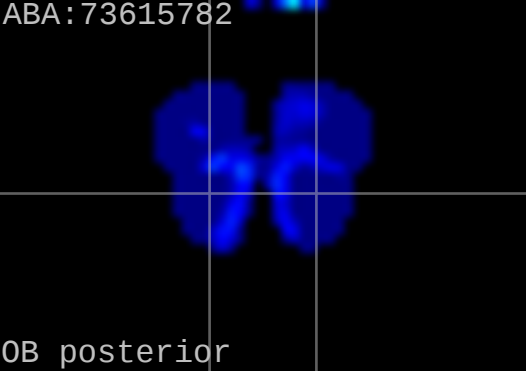

The image displays a brain scan with a blue highlighted region in the posterior area. A white crosshair is overlaid on the image, with the vertical line passing through the center of the blue region. The text 'ABA:73615782' is in the top left, and 'OB posterior' is in the bottom left.