ABA:73769324

ME

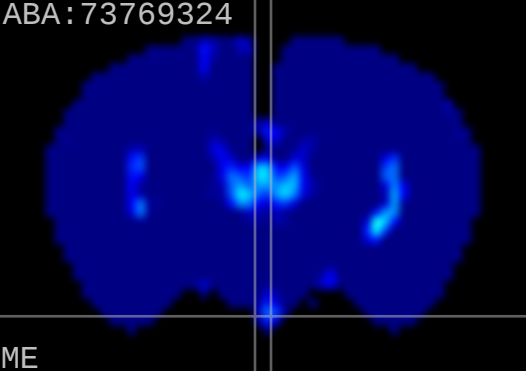

The image is a blue-toned axial brain scan. It shows a cross-section of a brain with a central bright region, likely representing the ventricles or a specific anatomical structure. A vertical line runs through the center of the image, possibly indicating a midline or a specific plane of section. The overall image has a grainy, high-contrast appearance typical of medical imaging.