ABA: 74047922

VMH



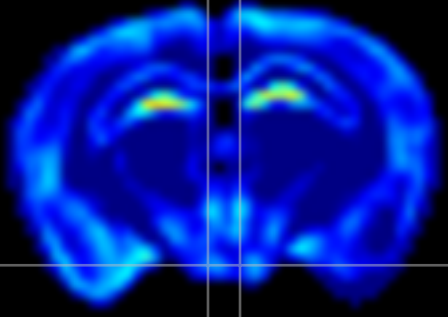

A coronal brain scan image showing a cross-section of the brain. The image is color-coded, with blue representing baseline activity and yellow/green indicating areas of increased activity. A prominent yellow-green region is visible in the medial prefrontal cortex (VMH) area, bilaterally. The image is overlaid with a white crosshair, with the vertical line passing through the center of the brain and the horizontal line passing through the level of the highlighted region.