ABA: 74357563

VPM/VPL

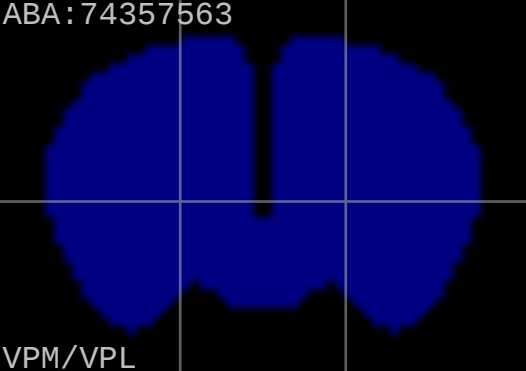

A blue brain slice, likely a coronal section, is shown against a black background. The brain slice has a central vertical slit and a horizontal line passing through its center. A white grid is overlaid on the image, with vertical lines at the center and approximately one-third and two-thirds of the width, and a horizontal line at the center.