ABA: 74357583

SN



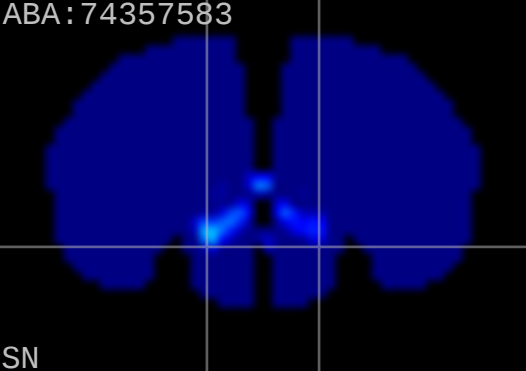

This is an axial PET scan of a human brain. The image shows a cross-section of the brain with a white grid overlay. A blue highlighted region is visible in the left hemisphere, indicating a lesion or area of interest. The text 'ABA: 74357583' is in the top left corner, and 'SN' is in the bottom left corner.