ABA:74431673

VMH

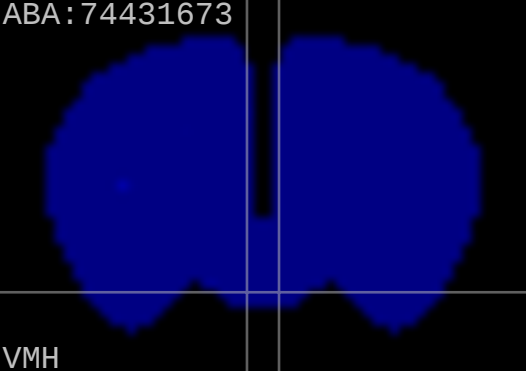

A coronal section of a brain, likely from a rodent, showing the bilateral distribution of the ventral medial hypothalamus (VMH). The VMH is highlighted in a solid blue color, forming a symmetrical, butterfly-like shape across the midline. The rest of the brain tissue is shown in grayscale. A vertical white line runs down the center, and a horizontal white line runs across the middle, intersecting at the center of the brain.