ABA:74512027

DM

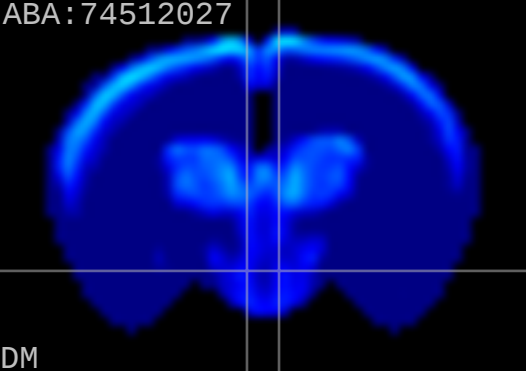

A coronal brain scan image, likely a PET or SPECT scan, showing a blue-colored brain structure against a black background. The image is bisected by a vertical white line. The text "ABA:74512027" is in the top left corner, and "DM" is in the bottom left corner. The brain structure shows a central region of higher intensity, possibly representing the thalamus or basal ganglia, surrounded by a less intense outer ring.