ABA:74512048

Pn

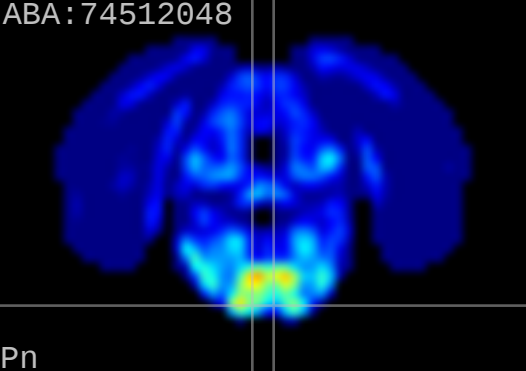

A brain scan image, likely a PET or SPECT scan, showing a cross-section of a brain. The image is predominantly blue, indicating low activity, with a central region of higher activity shown in yellow and orange. A vertical line and a horizontal line intersect at the center of the brain. The text 'ABA:74512048' is located in the top left corner, and 'Pn' is in the bottom left corner.