ABA:74562284

LH

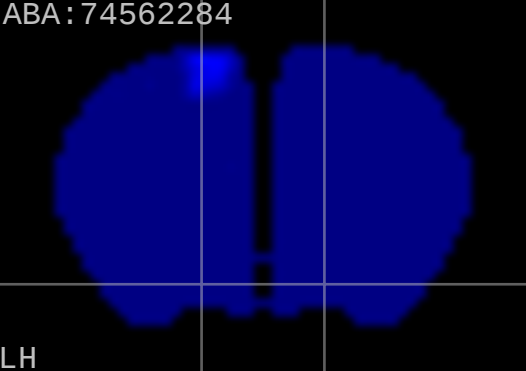

A coronal brain scan image, likely an MRI, showing a cross-section of the brain. A blue highlighted region is visible in the left hemisphere, indicating an area of interest or abnormality. The image is overlaid with a white crosshair. The text 'ABA:74562284' is in the top left corner, and 'LH' is in the bottom left corner.