ABA:74658081

VPM/VPL



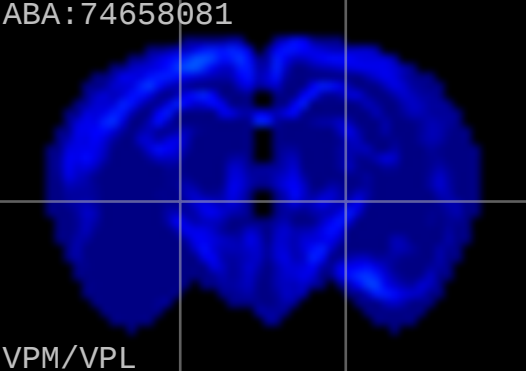

This figure shows an axial brain scan with a blue-colored region of activation. The activation is primarily located in the posterior parietal cortex, specifically in the areas of the VPM (ventral posterior medial) and VPL (ventral posterior lateral) nuclei. The image is overlaid with a white grid, and the text 'ABA:74658081' is in the top left and 'VPM/VPL' is in the bottom left.