ABA: 74819329

A posterior

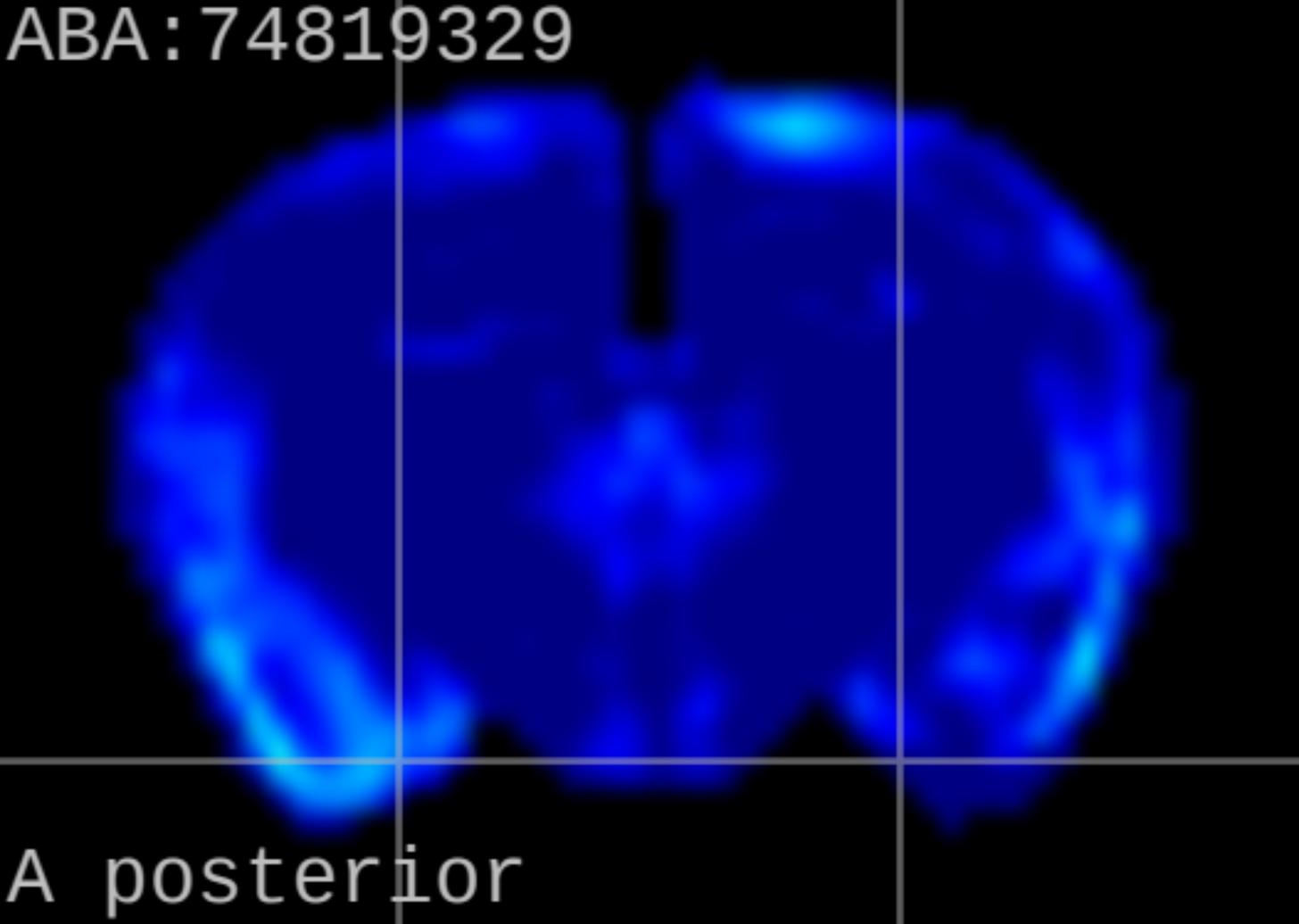

An axial brain scan showing a cross-section of the brain. The image is predominantly blue, with a central dark region representing the brain's midline. The scan is overlaid with a white grid. The text "ABA: 74819329" is located in the top left corner, and "A posterior" is located in the bottom left corner.