ABA:74881744

VPM/VPL

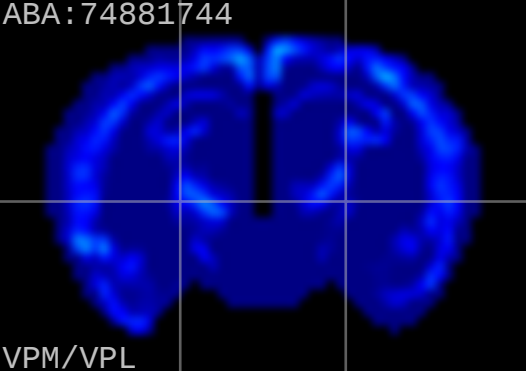

An axial brain scan image showing a blue-colored region of activation. The image is divided into four quadrants by a vertical and a horizontal white line. The blue region is primarily located in the lateral and posterior areas of the brain, consistent with the VPM/VPL (Ventral Posterior Medial/Ventral Posterior Lateral) region. The central area, including the brainstem and ventricles, is black.