ABA: 74988334

Hb

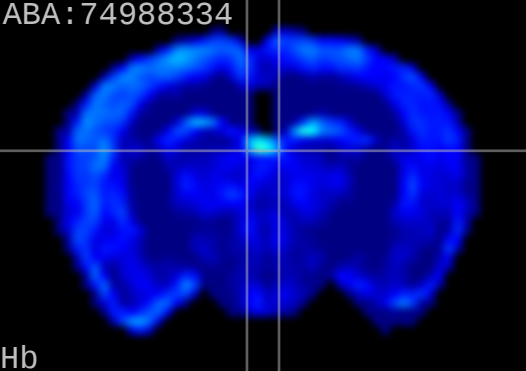

A coronal brain scan image, likely an MRI or PET scan, showing a cross-section of the brain. The image is predominantly blue, with a central region of higher intensity (yellow/white) indicating a focal point or lesion. A vertical line and a horizontal line intersect at the center of the brain, dividing it into four quadrants. The text "ABA: 74988334" is located in the top left corner, and "Hb" is in the bottom left corner.