ABA:75077232

VMH

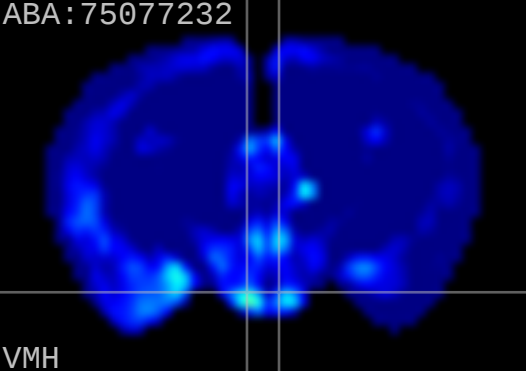

A coronal brain scan image, likely from a rodent, showing a blue-colored region of interest in the ventral medial hypothalamus (VMH). The image is overlaid with a white crosshair. The text "ABA:75077232" is in the top left, and "VMH" is in the bottom left.