ABA:75214735

DM

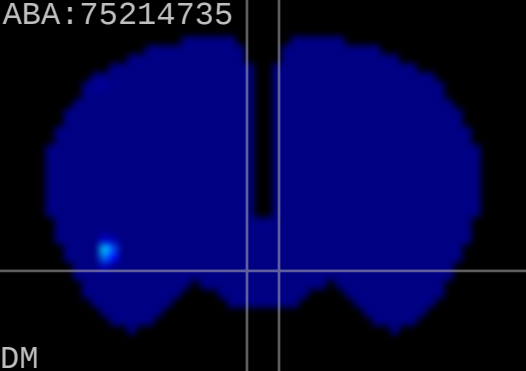

A blue brain scan image, likely a PET or SPECT scan, showing a cross-section of a brain. The image is divided into four quadrants by a white crosshair. A small, bright, circular spot is visible in the lower-left quadrant, indicating a localized area of high activity or uptake. The rest of the brain area is a uniform blue color.