ABA:75774651

DM

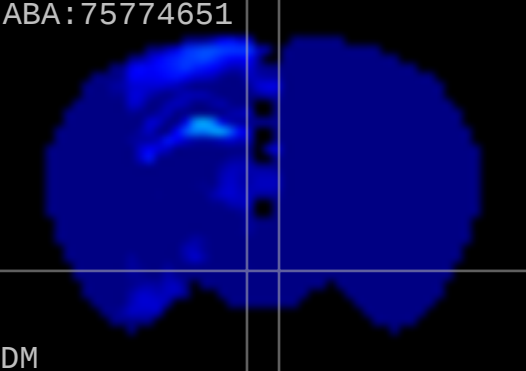

A coronal brain MRI scan showing a bright blue lesion in the left hemisphere, labeled ABA:75774651 and DM. The image is divided into four quadrants by a white crosshair.