ABA:77332096

VPM/VPL

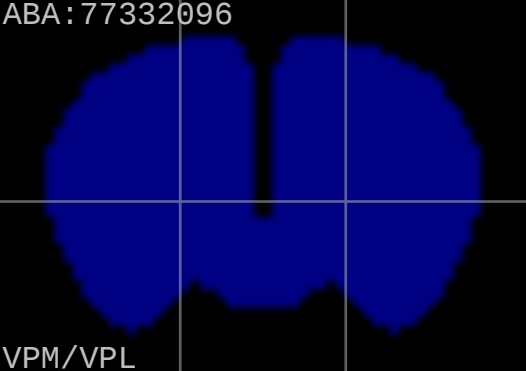

A coronal brain slice showing a blue highlighted region in the posterior parietal cortex, labeled VPM/VPL. The image is divided into four quadrants by a horizontal and vertical white line. The blue region is located in the upper-left and upper-right quadrants, with a small gap in the center. The text "ABA:77332096" is in the top-left corner and "VPM/VPL" is in the bottom-left corner.