ABA:77932819

OB anterior

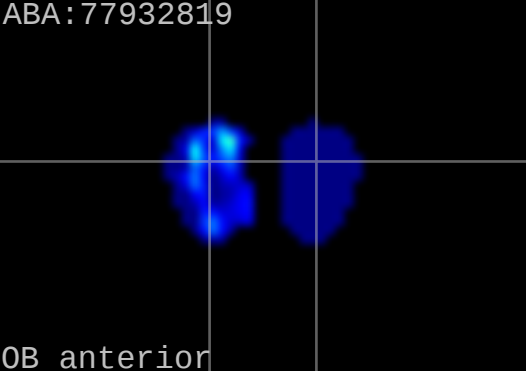

A PET scan image showing two distinct regions of blue activity on a black background. The regions are roughly oval-shaped and positioned symmetrically on either side of a central vertical line. A white crosshair is overlaid on the image, with a vertical line passing through the center of the two regions and a horizontal line passing through the middle of the image.