ABA:79588290

Pn

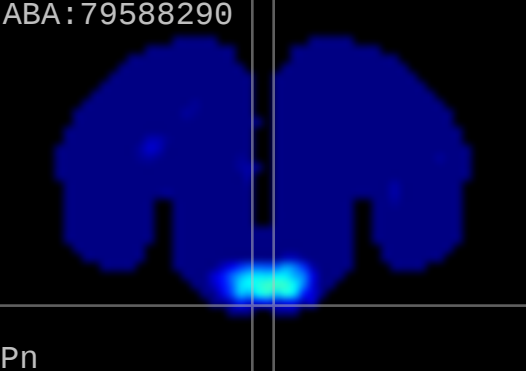

A brain scan image, likely a PET or SPECT scan, showing a cross-section of a brain. The image is predominantly black, with a blue highlighted region at the bottom center, indicating a specific area of interest. The blue region is bright and has a yellowish-white core, suggesting high intensity or activity. The overall shape of the brain is visible as a dark, irregular outline.